

## Revision von zwei Implantatkronen im Frontzahnbereich

# Teamkommunikation und Ästhetik

Ein Beitrag von Dr. Alexander Volkmann



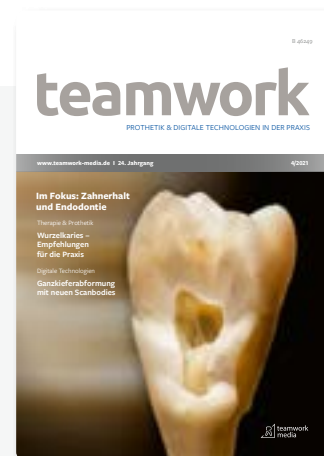

## Literaturangabe

- [1] BouSerhal C, Jacobs R, Quiryne M, van Steenberghe D: Imaging technique selection for the preoperative planning of oral implants: a review of the literature. Clin Implant Dent Relat Res. 2002;4(3):156-72.]
- [2] Happe A, Fehmer V, Herklotz I, Nickenig HJ, Sailer I. Possibilities and limitations of computer-assisted implant planning and guided surgery in the anterior region. Int J Comput Dent. 2018;21(2):147-162
- [3] Kokich VO, Kokick VG, Kiyak HA. Perceptions of dental professionals and laypersons to altered dental esthetics: asymmetric and symmetric situations. Am J Orthod Dentofacial Orthop. 2006 Aug;130(2):141-51
- [4] Tyndall DA, Price JB, Tetradis S, Ganz SD, Hildebolt C, Scarfe WC. American Academy of Oral and Maxillofacial Radiology: Position statement of the American Academy of Oral and Maxillofacial Radiology on selection criteria for the use of radiology in dental implantology with emphasis on cone beam computed tomography. Oral Surg Oral Med Oral Pathol Oral Radiol. 2012 Jun;113(6):817-826